506
15

CRUVEILHIER

ANATOMIE

LÉSIONS DE L'APPAREIL DE LA LOCOMOTION

PLANCHES

I.

F 164

VICES DE CONFORMATION.

Déplacemens congéniaux, Pieds-bots.

Fig. 4.

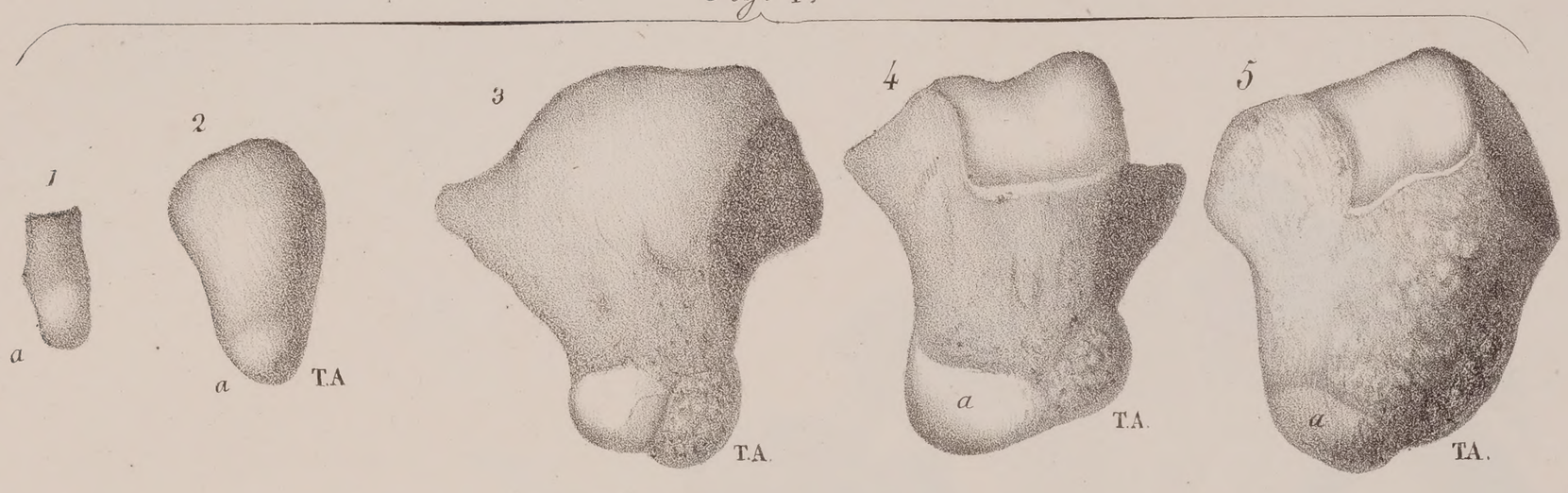

Fig. 1.

Fig. 2.

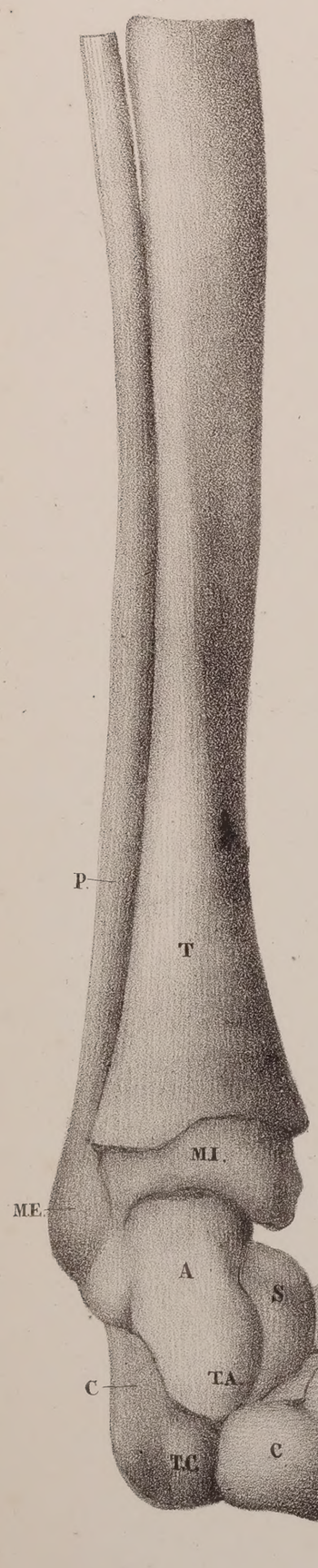

Fig. 5.

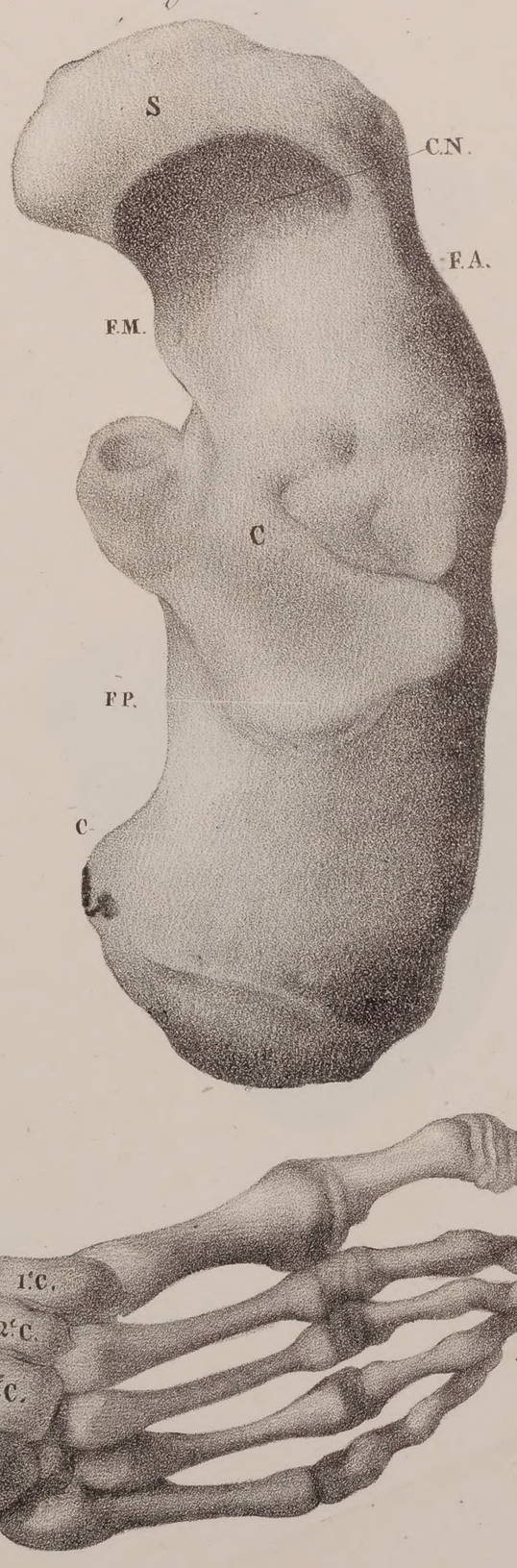

Fig. 6'

Fig. 6''

Fig. 6.

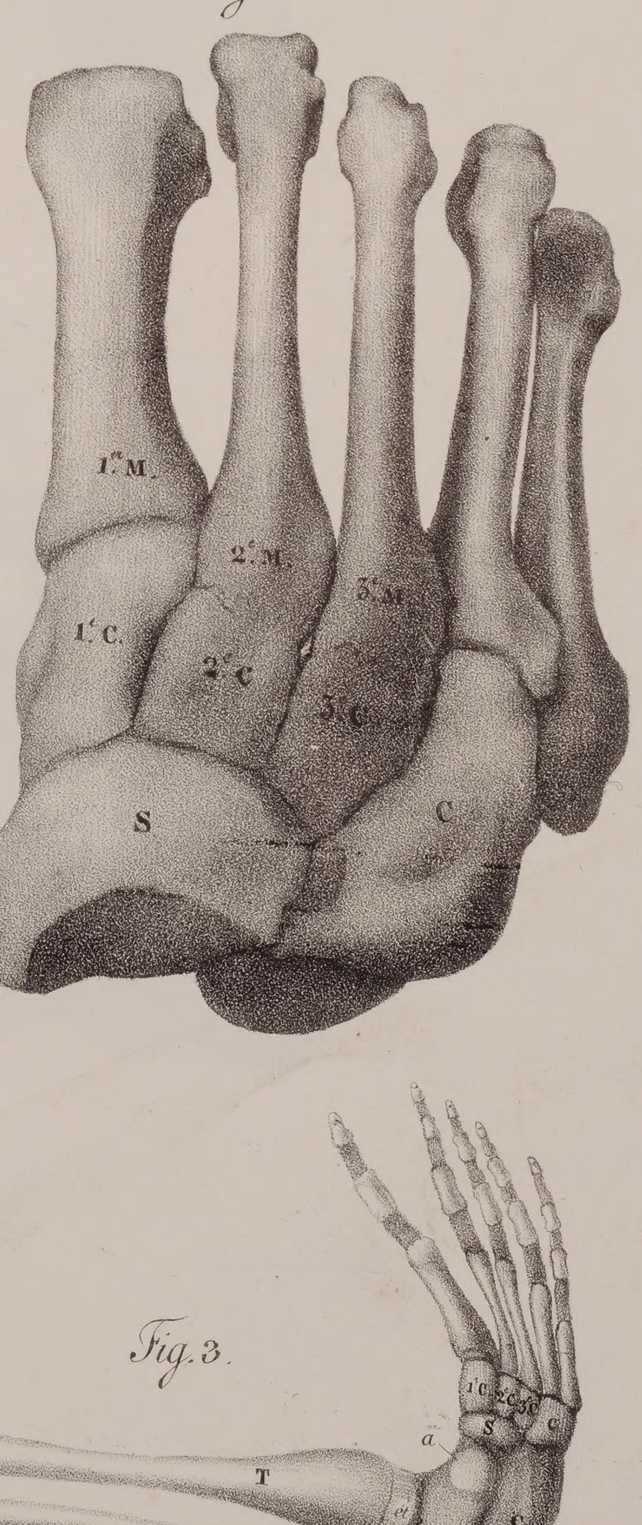

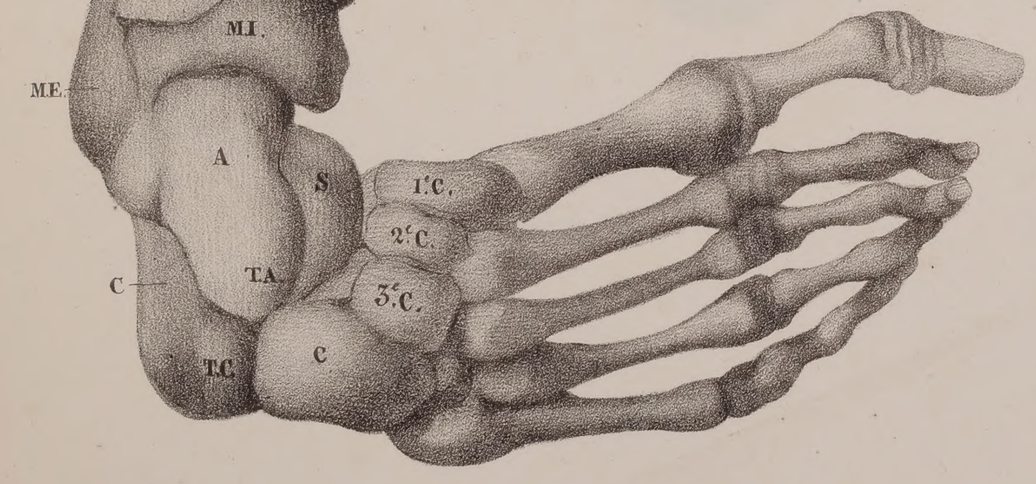

Fig. 3.

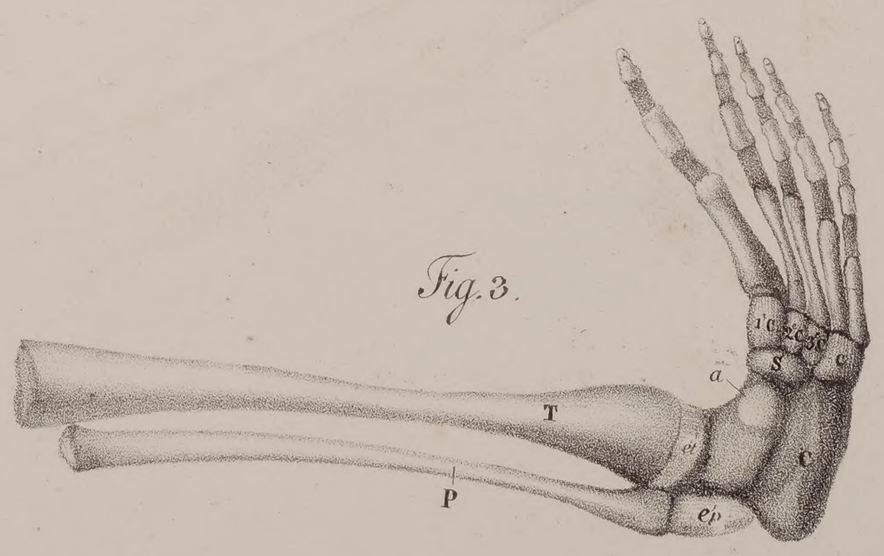

J. G. Martin del.

Lith. de Langlume.

MALADIES DE LA COLONNE VERTÉBRALE.

Fig. 1.

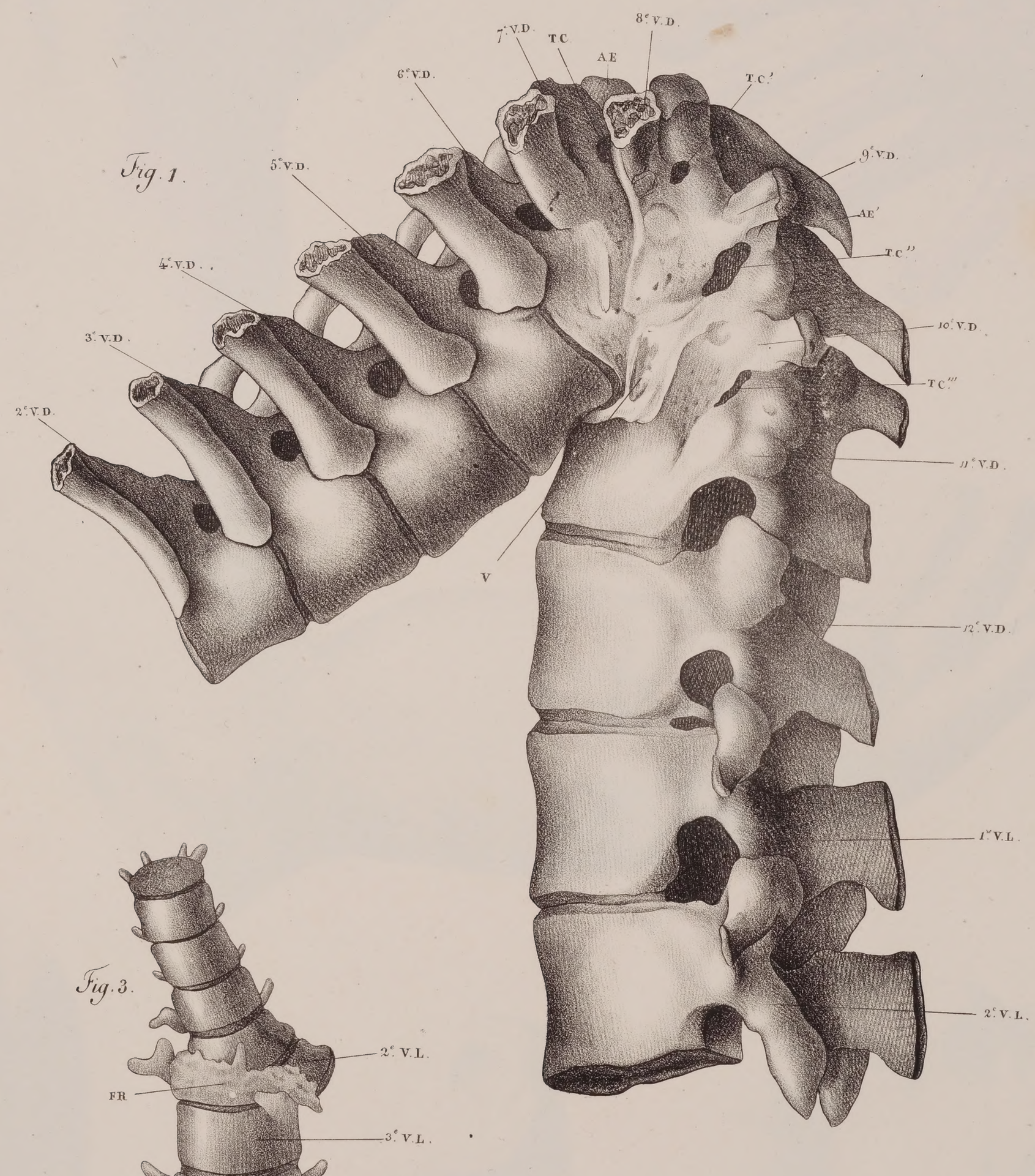

Fig. 3.

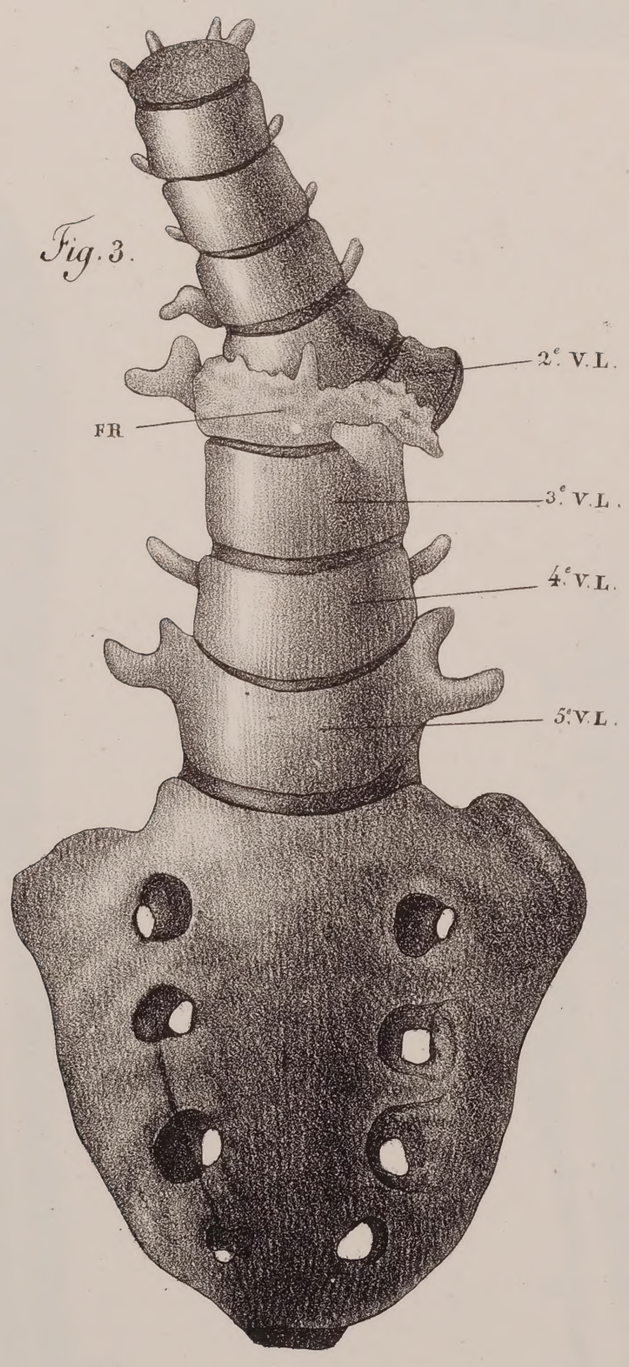

Fig. 2.

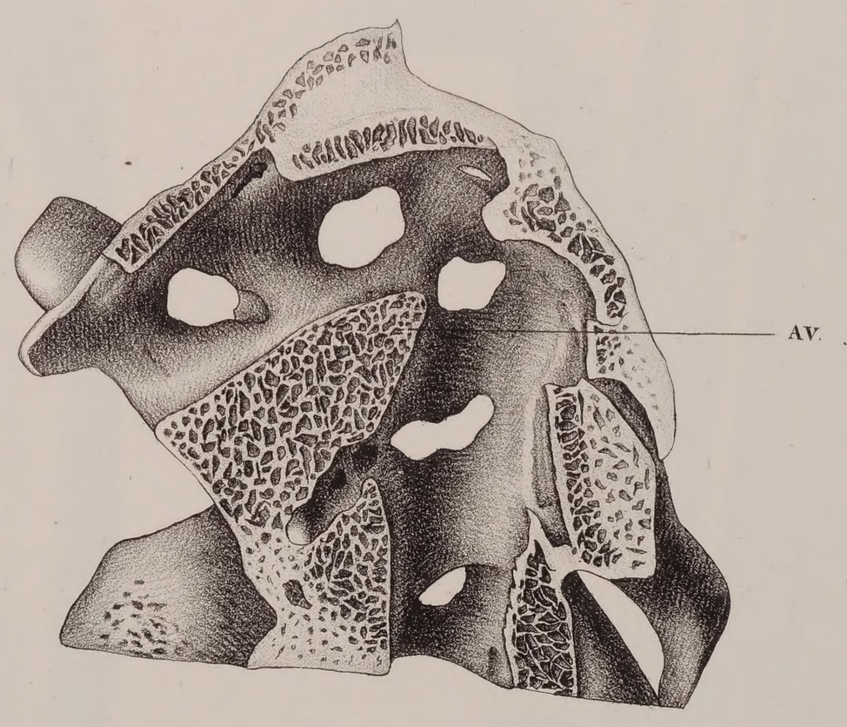

J. G. Martin del.

Lith. de Langlumé

9.e Livraison Pl.2

MALADIES DES ARTICULATIONS. (Luxations de la main sur l'avant-bras.)

Fig. 1.

Fig. 5.

Fig. 2.

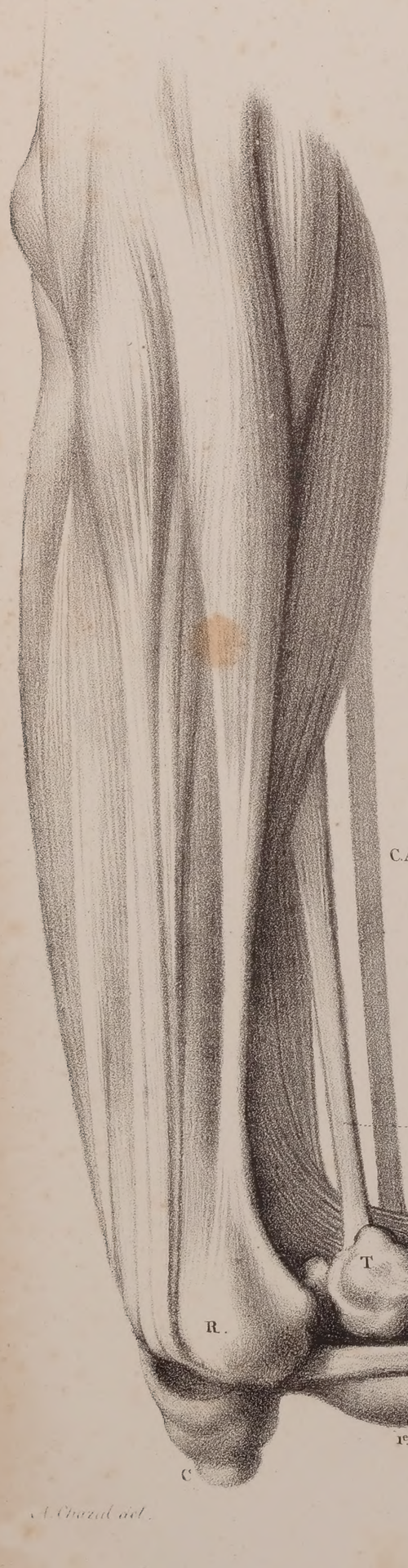

Fig. 4.

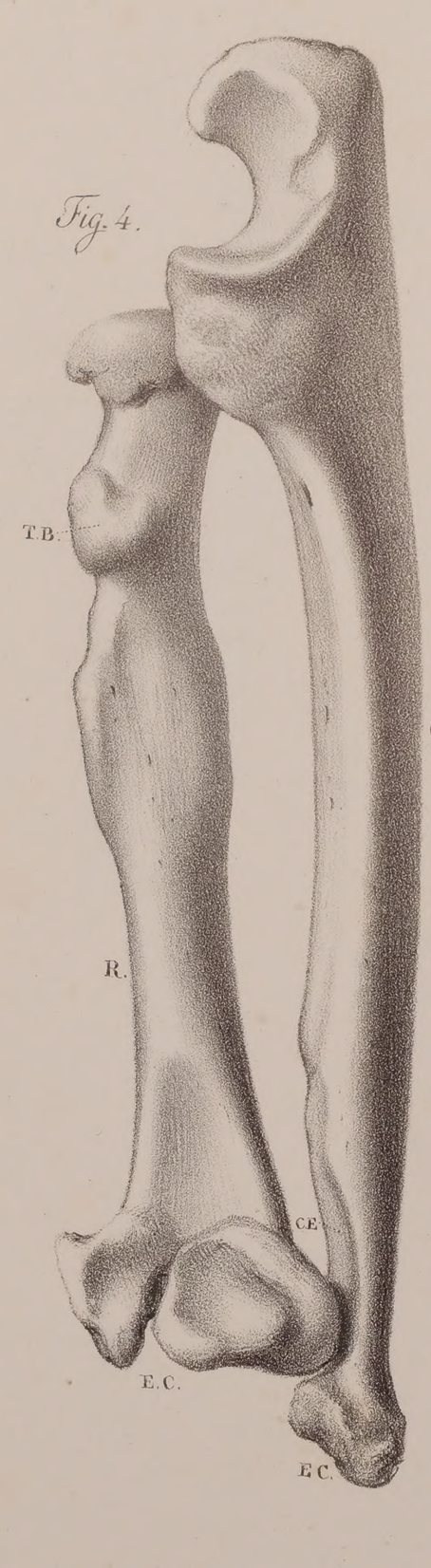

Fig. 3.

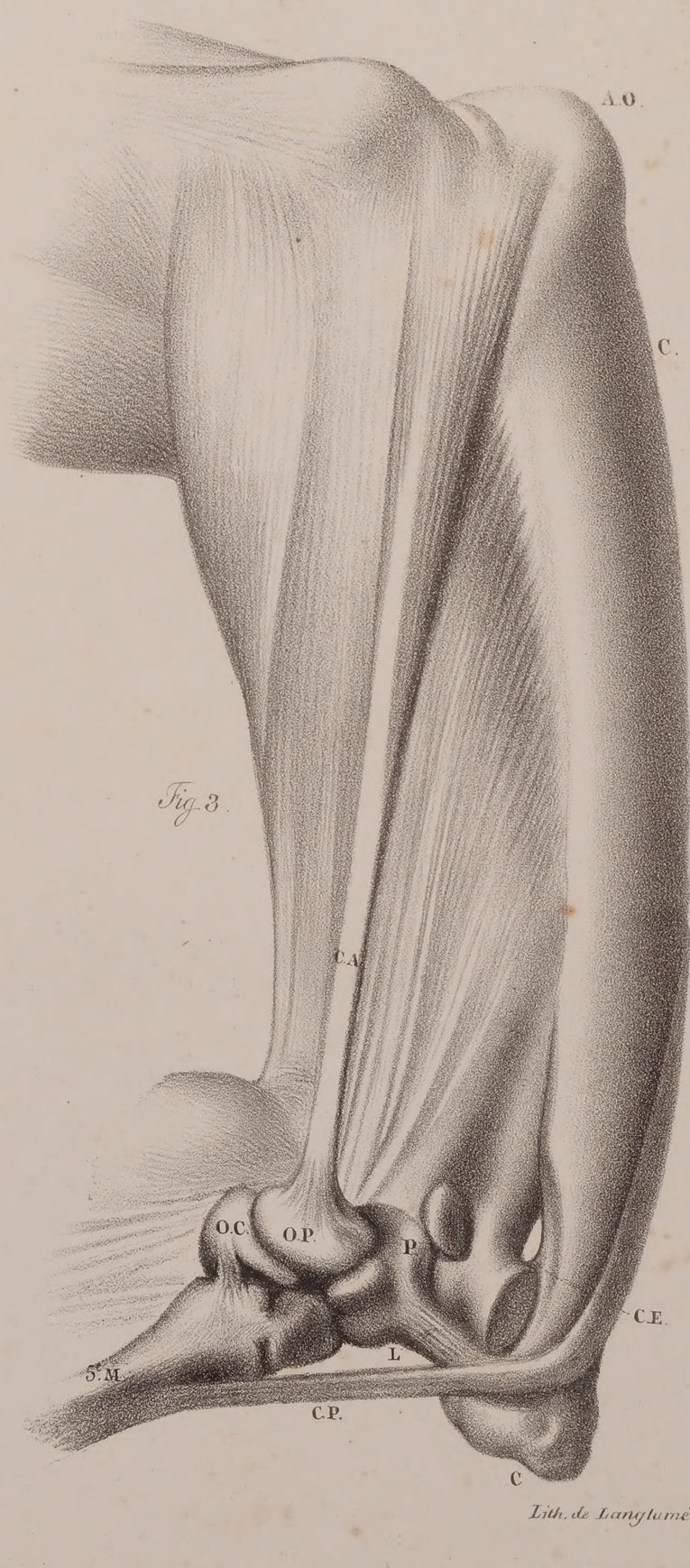

A. Chazal del.

Lith. de Langlumé

MALADIES DES MUSCLES.

17.e Livraison, Pl. 3.

Fig. 1.

Fig. 2.

Fig. 3.

Fig. 3'.

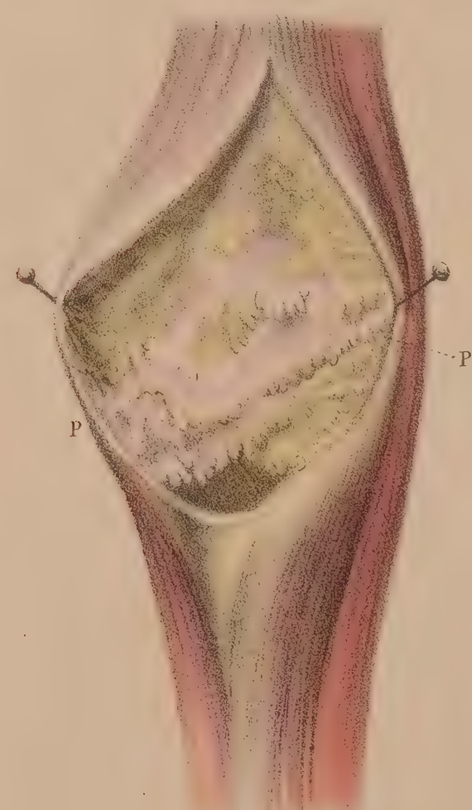

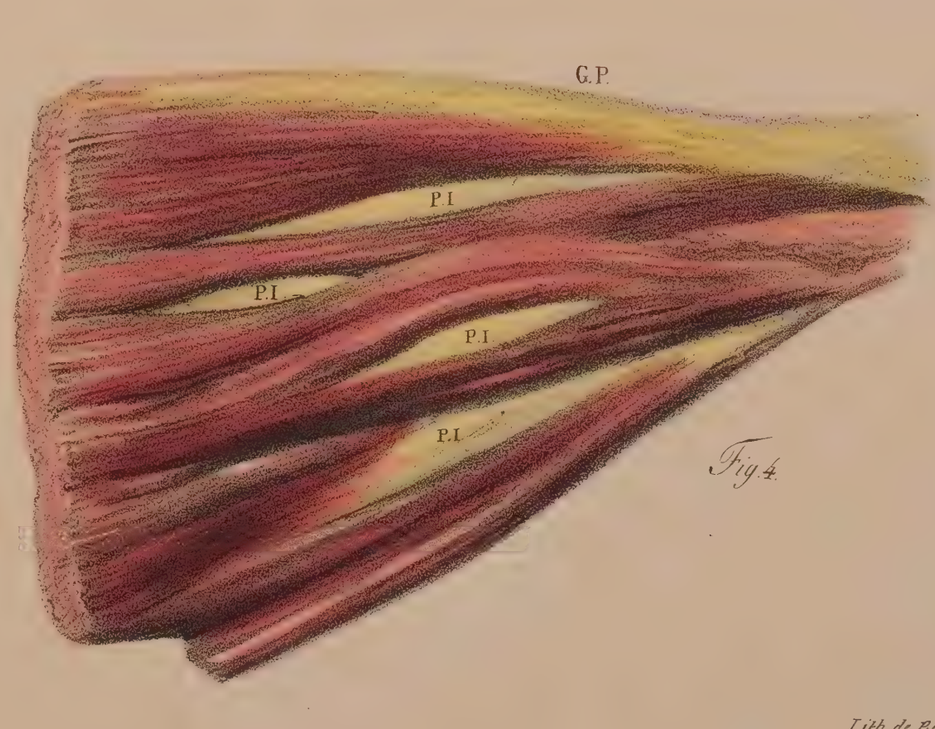

Fig. 4.

A. Chazal.

Lith. de Benard.

25 Livraison Pl. 4.

MALADIES DES OS.

Luxation spontanée de la 1re vertebre cervicale sur la 2de et sur l'occipital. compression de la malle épinière.

Fig. 1.

Fig. 2.

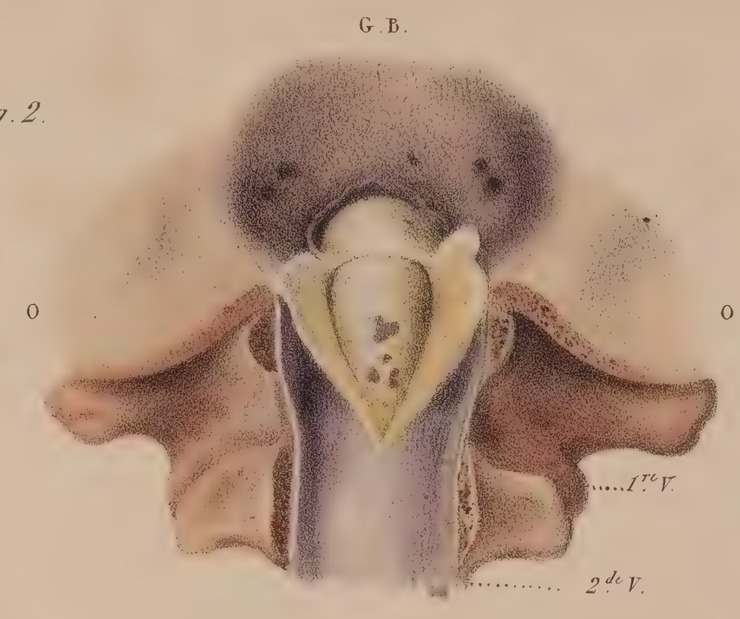

Fig. 3.

Fig. 4.

Fig. 5.

A. Chazal del.

Lith. de Benard et Frey.

MALADIES DE LA MAIN.

34.e Livraison Pl. 1.

Usure des Cartilages — Luxations consécutives.

Fig. 1.

Fig. 2.

Fig. 3

Fig. 4.

A. Chazal del

Im. de Lemercier, Benard et C.

21.e Livraison, Pl.2.

MALADIES DES OS

Fig. 1.

Fig. 2.

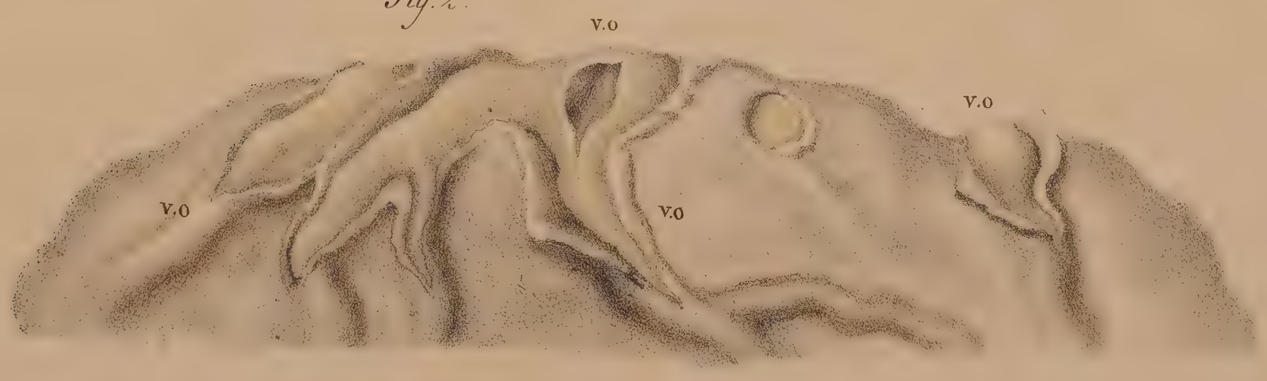

A. Chazal del.

Lith. de Benard

MALADIES DES OS.

(Humerus.)

34e Livraison Pl 4

Fig. 1.

Fig. 2.

A. Chazal del.

Im. de Lemercier, Benard et C.

MALADIES DES OS.

(*Bassin.*)

34.e Livraison Pl. 5

Fig. 1.

Fig. 2.

A. Chazal del

Im. de Lemercier, Benard et C.

MALADIES DES OS.

21.e Livraison. Pl. 1.

Fig. 1.

Fig. 2.

Fig. 3.

A. Chazal del.t

Litho. de Benard.r

MALADIES DES OS.

Tumeurs érectiles des os du crâne.

Fig. 1.

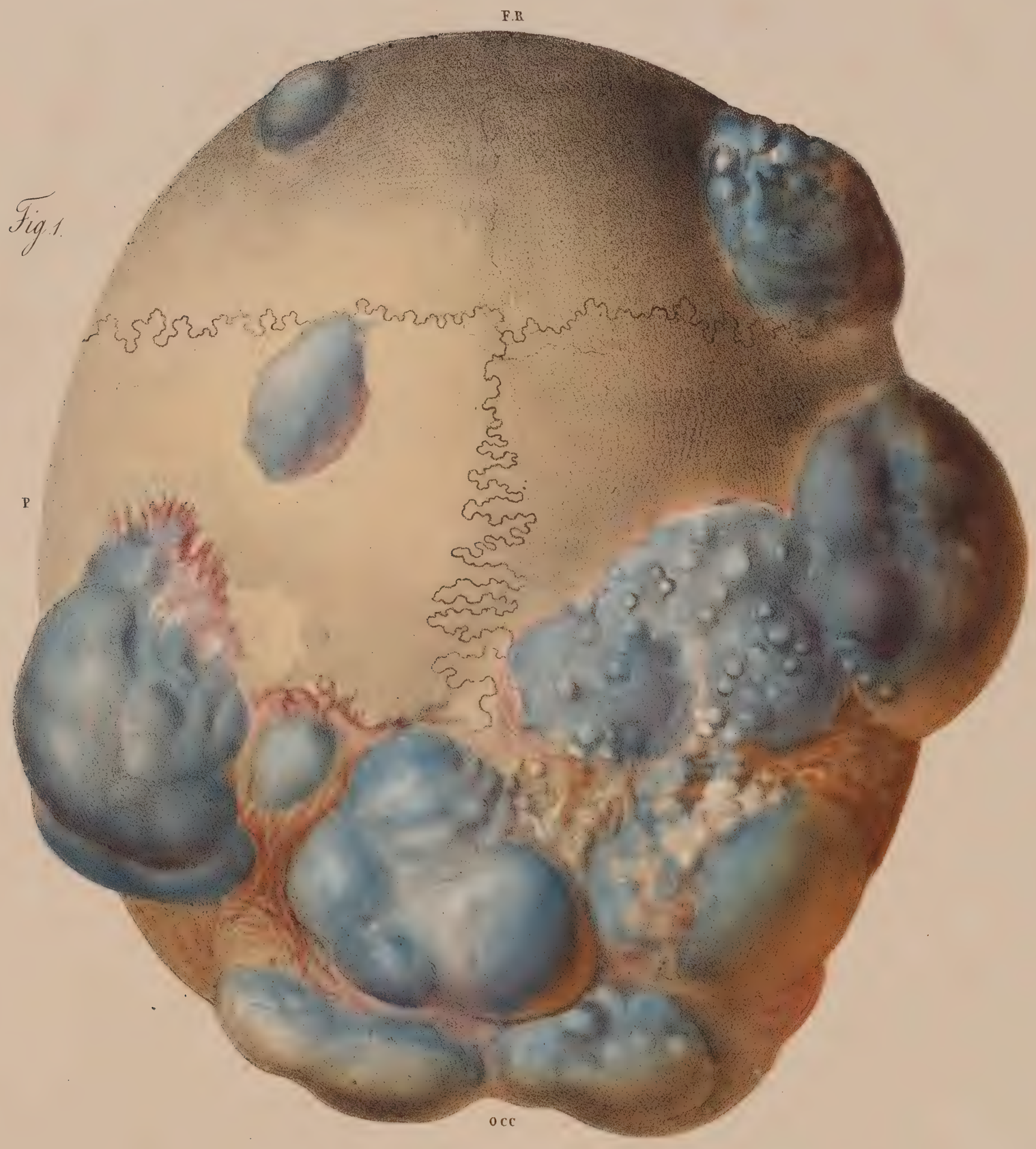

Fig. 3.

Fig. 2.

A. Chazal del.

Im. de Lemercier, Benard et Cie